

Case History

This report is AI computer generated. Request a specialist consultation for any questions.

Reported February 01, 2026 9:42AM
Completed February 01, 2026 2:54PM

Birthdate 2021-07-31
Breed Goldendoodle
Gender Male
Neutered Yes Species
Dog Weight 28.4Kg

Specialist Findings

SI mechanical obstruction -
Gastrointestinal

Likely ▲

Gastric distension - Gastrointestinal

Likely ▲

Colitis - Gastrointestinal

Possible ▲

Gastroenteritis - Gastrointestinal

Possible ▲

Checked

Hepatobiliary

▲ Normal

Spleen

▲ Normal

Urogenital

▲ Normal

Peritoneal space

▲ Normal

Musculoskeletal

▲ Normal

Patient Images



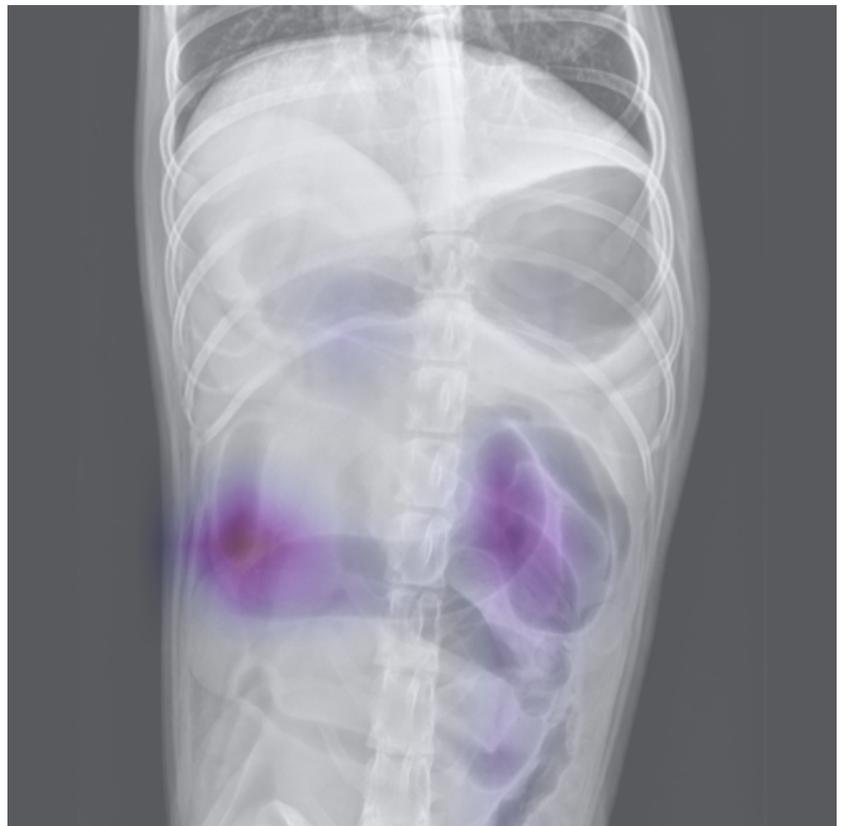

SI mechanical obstruction



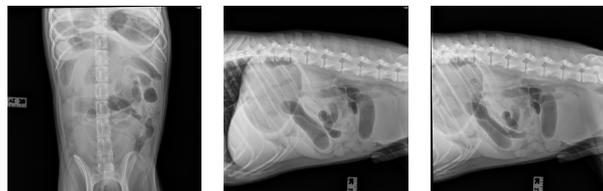

Detailed Findings

SI mechanical obstruction

This likely finding was detected in 5 images.



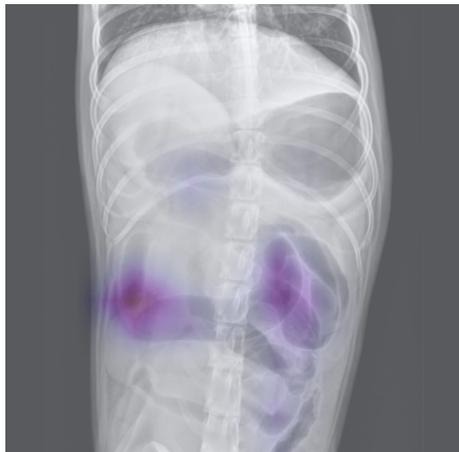

Gastric distension

This likely finding was detected in 5 images.



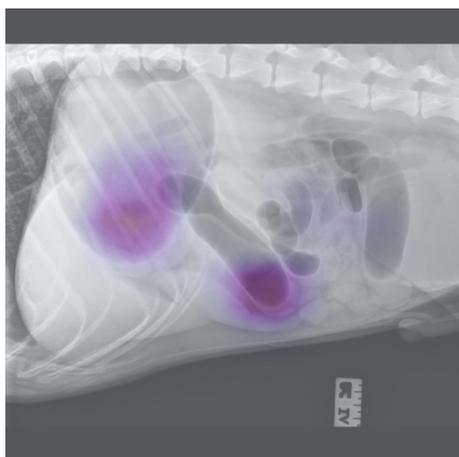

Colitis

This possible finding was detected in 3 images.



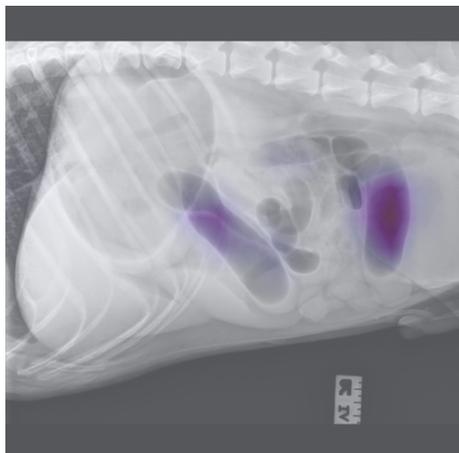

Gastroenteritis

This possible finding was detected in 1 image.

